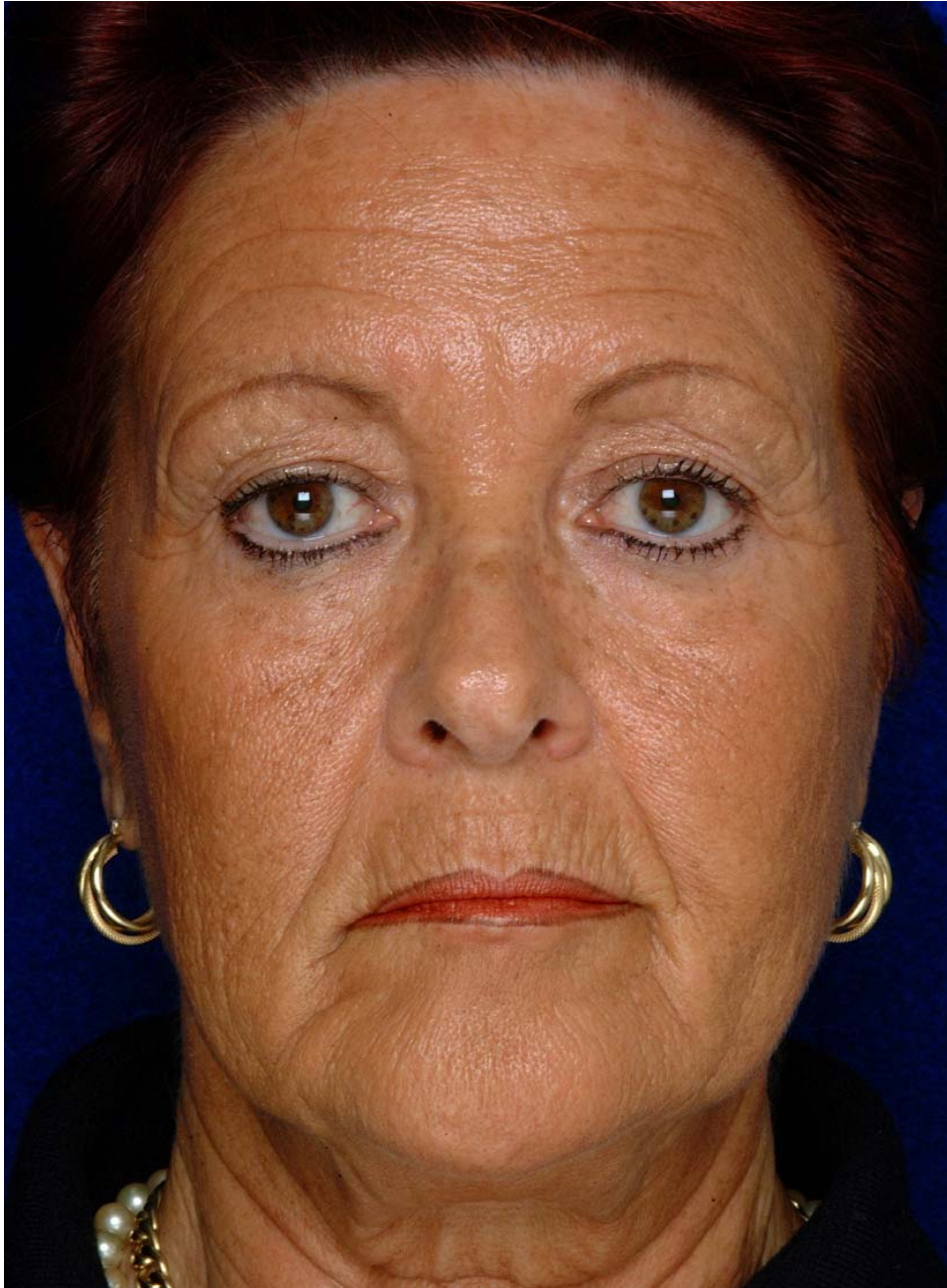
Clinical case n° 9
Fig. 9-01 frontal view



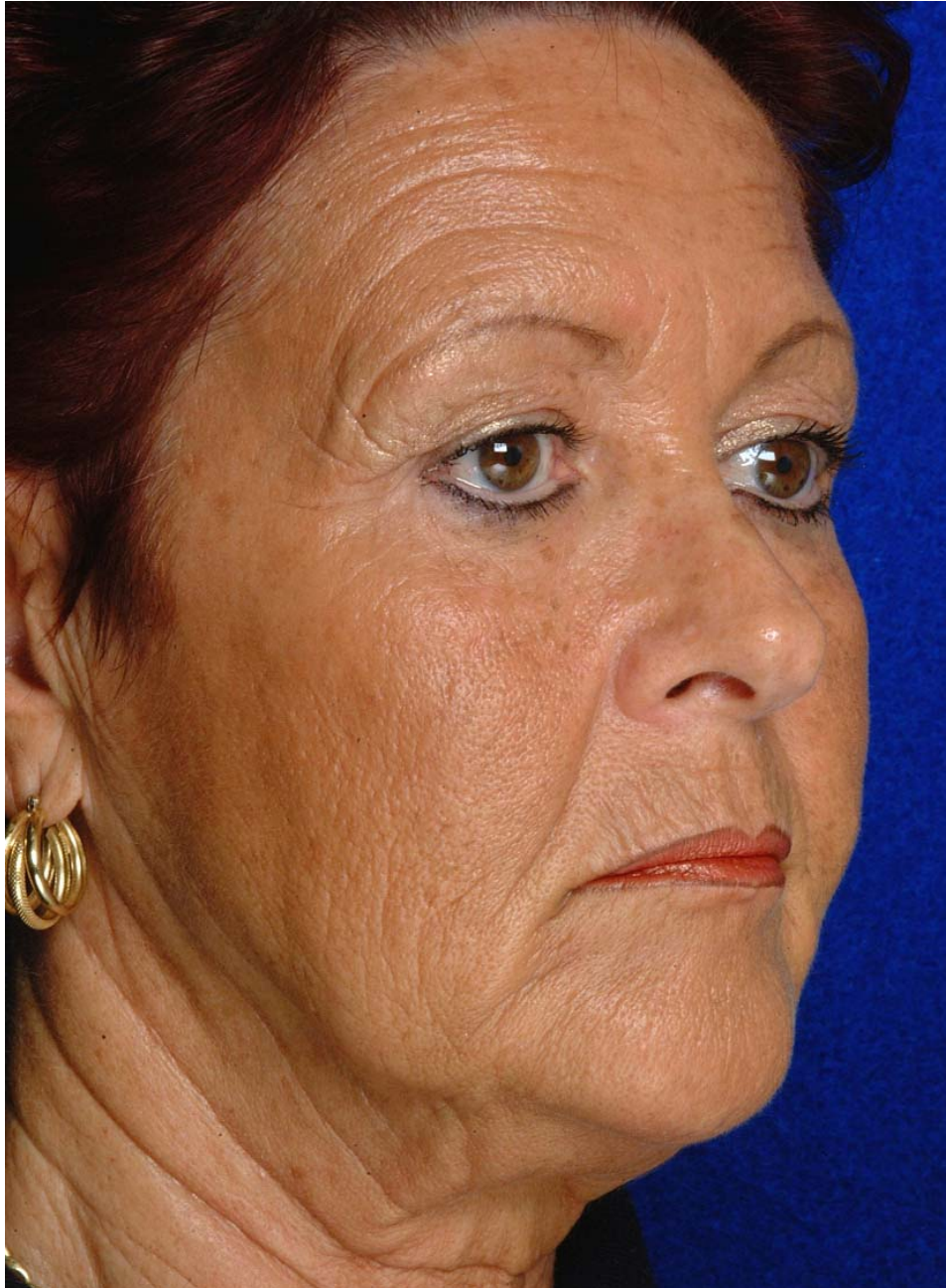

Clinical case n° 9
Fig. 9-02 oblique right view



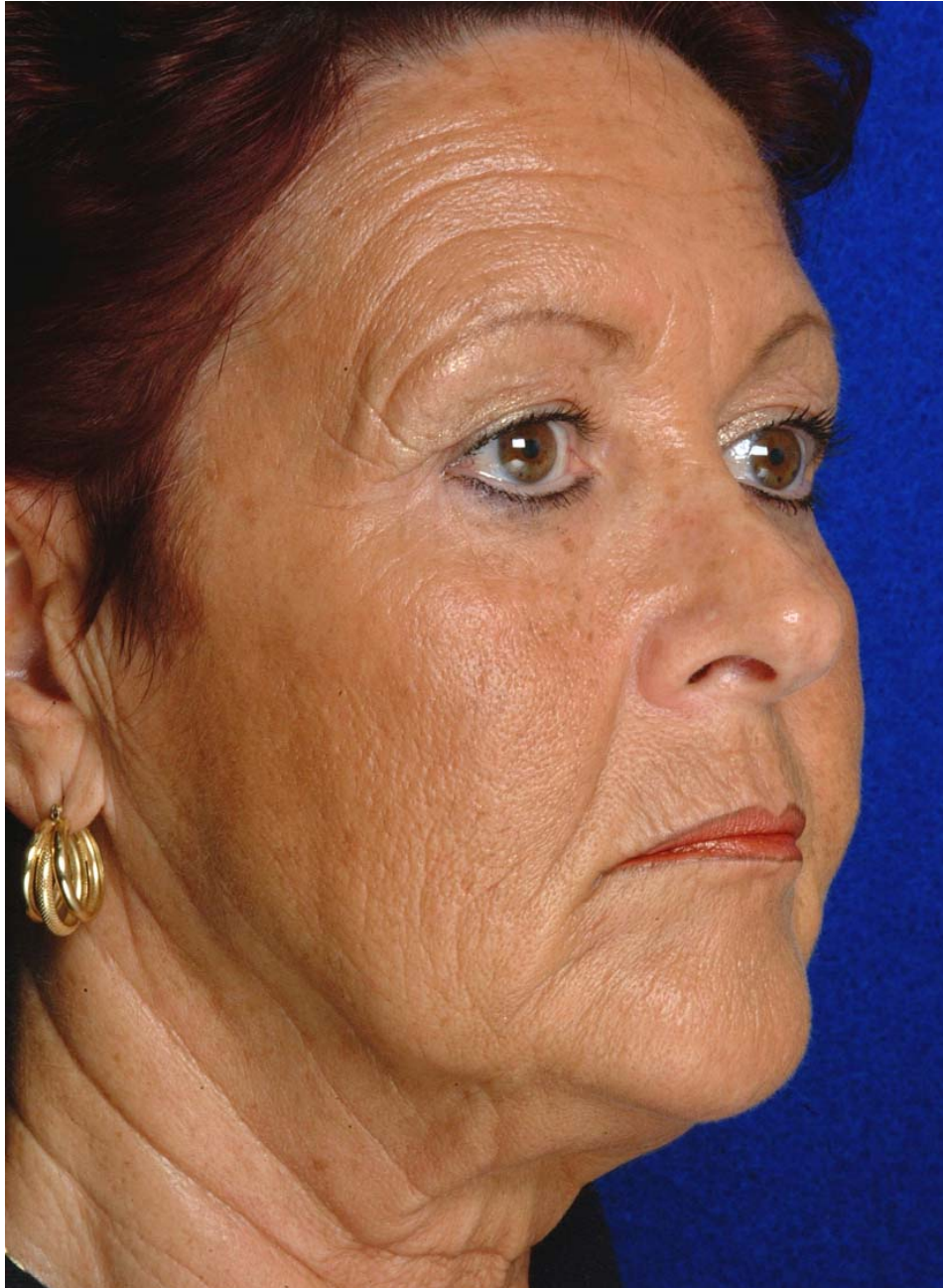

Clinical case n° 9
Fig. 9-03 oblique right view



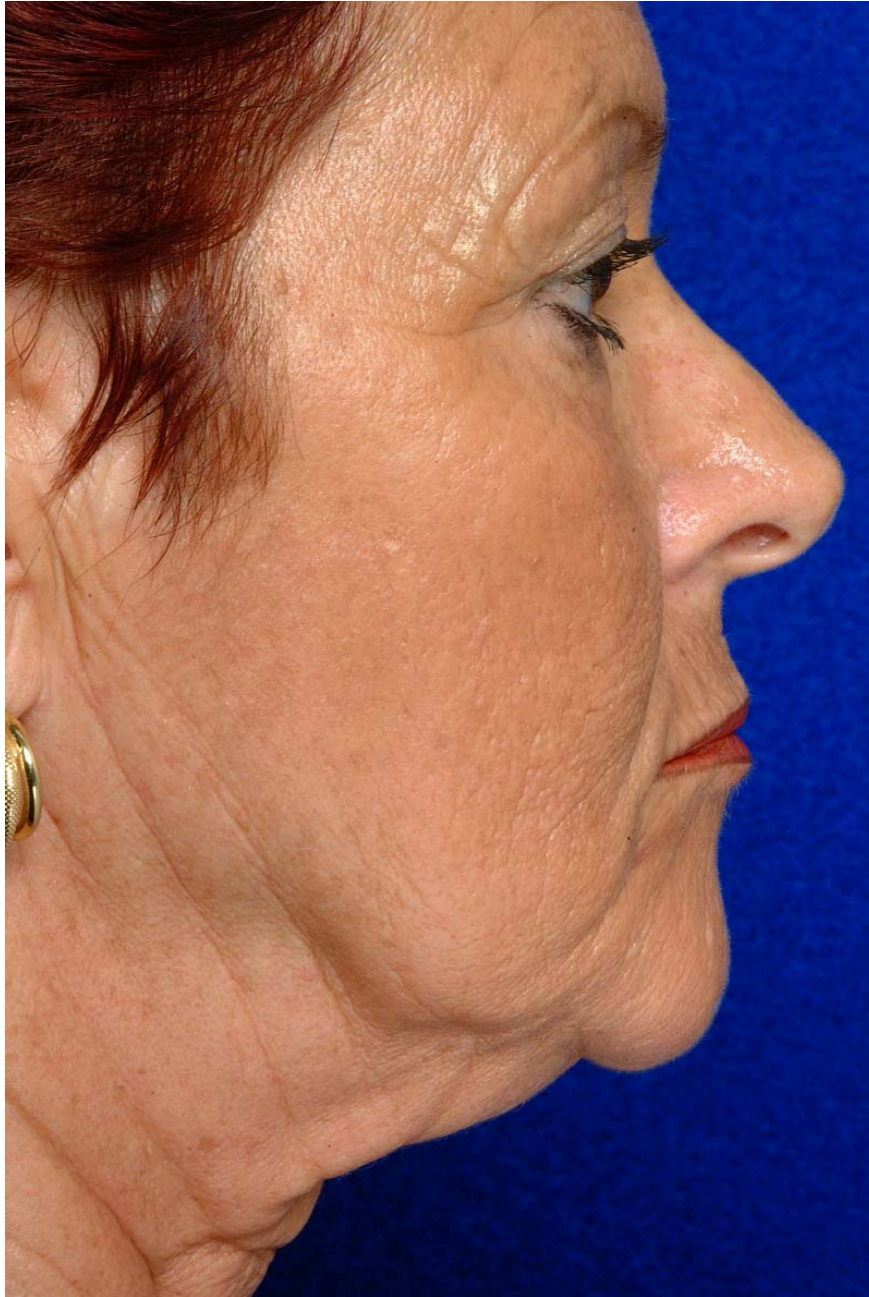

Clinical case n° 9
Fig. 9-04 profile view



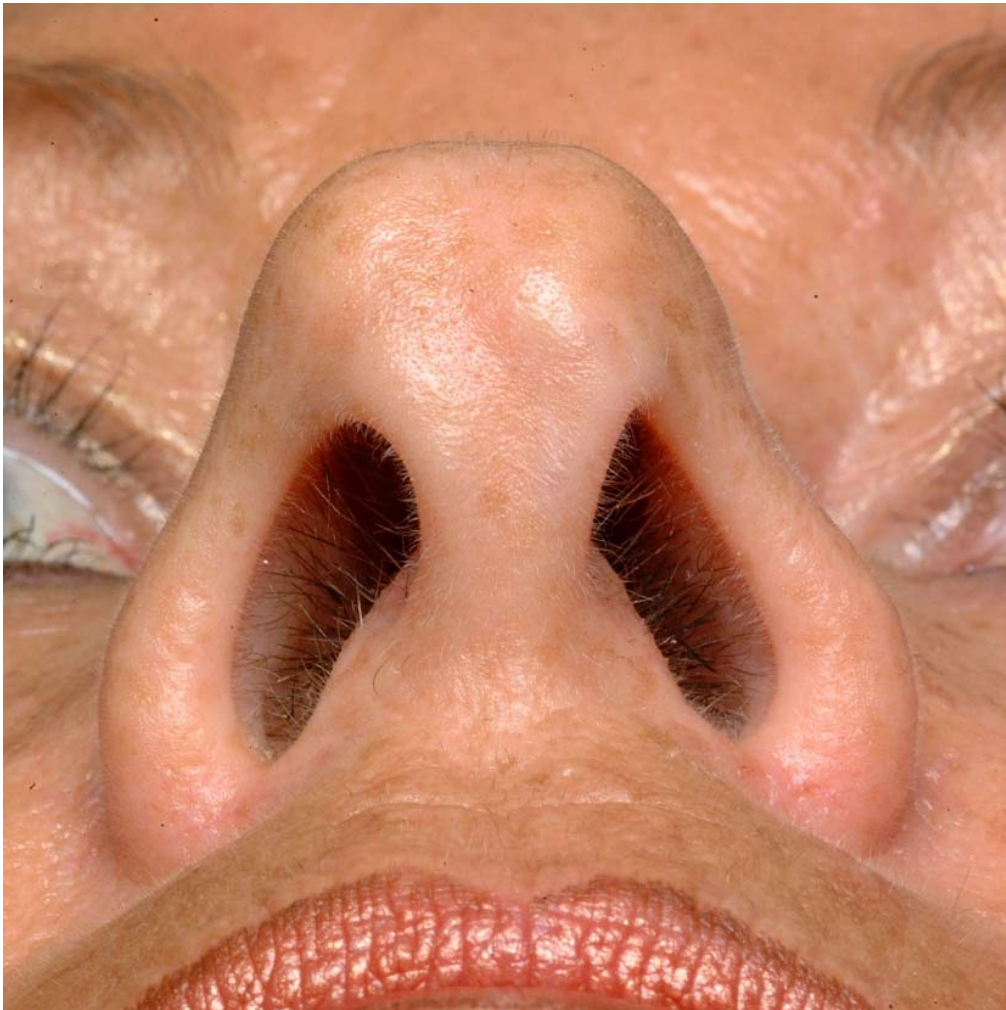

Clinical case n° 9
Fig. 9-05 nasal base view



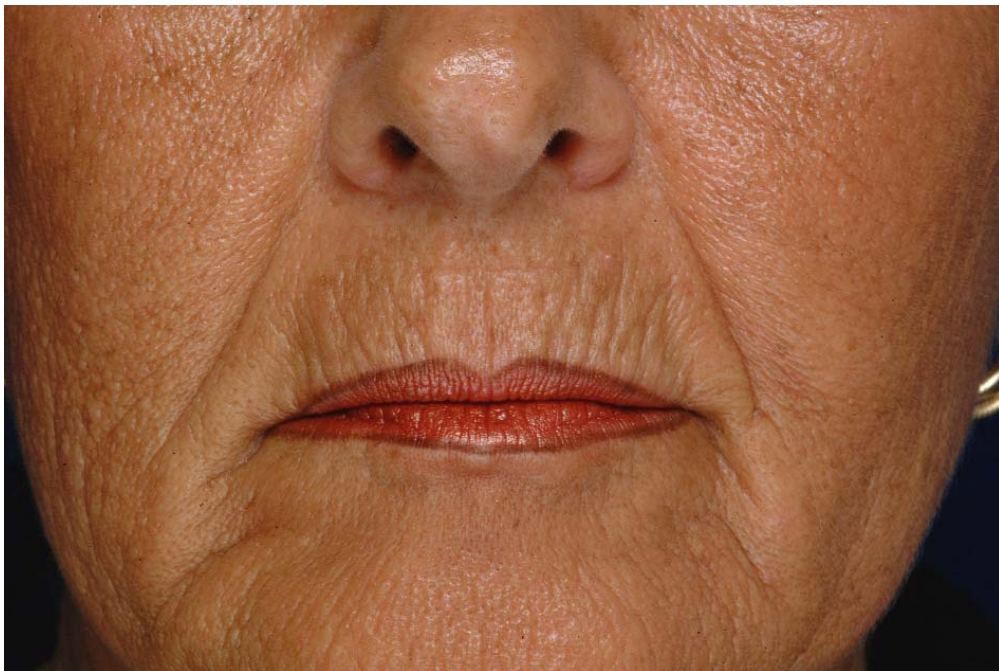

Clinical case n° 9
Fig. 9-06 lips close-up



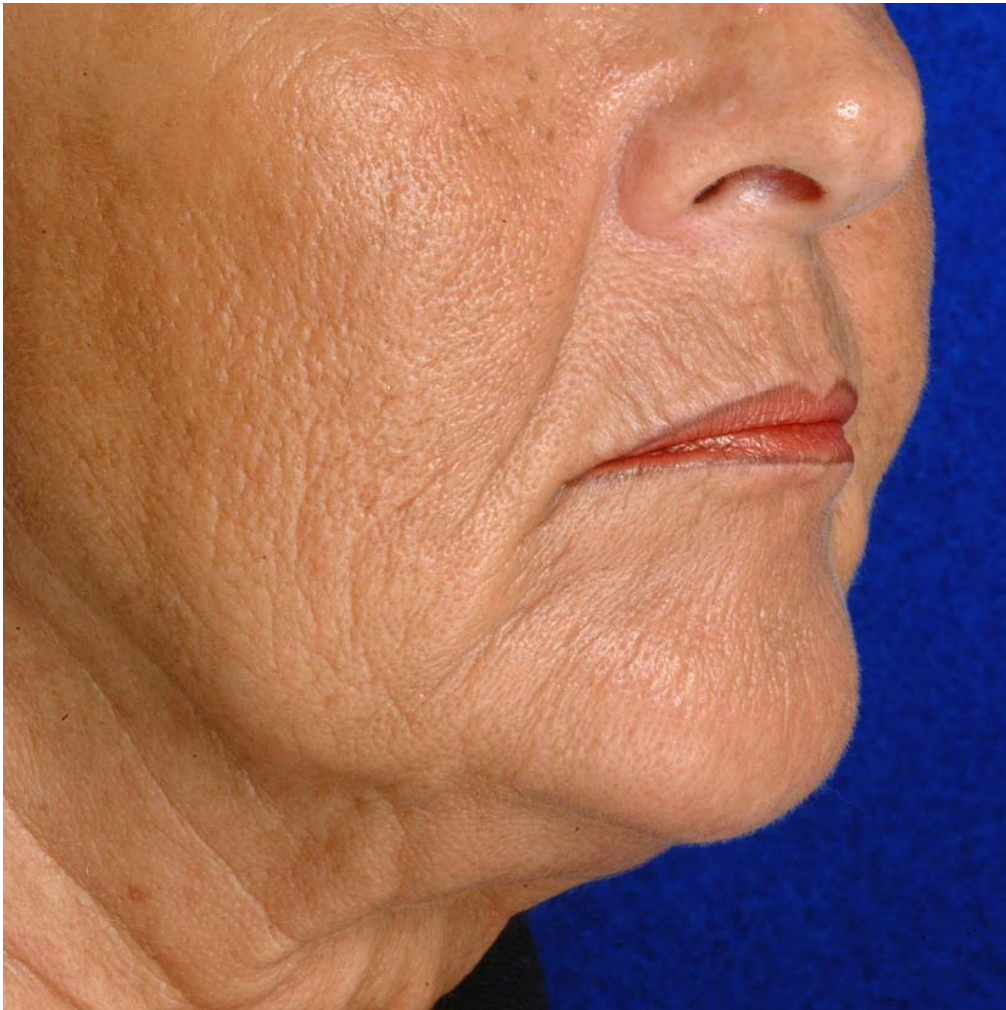

Clinical case n° 9
Fig. 9-07 lips oblique view



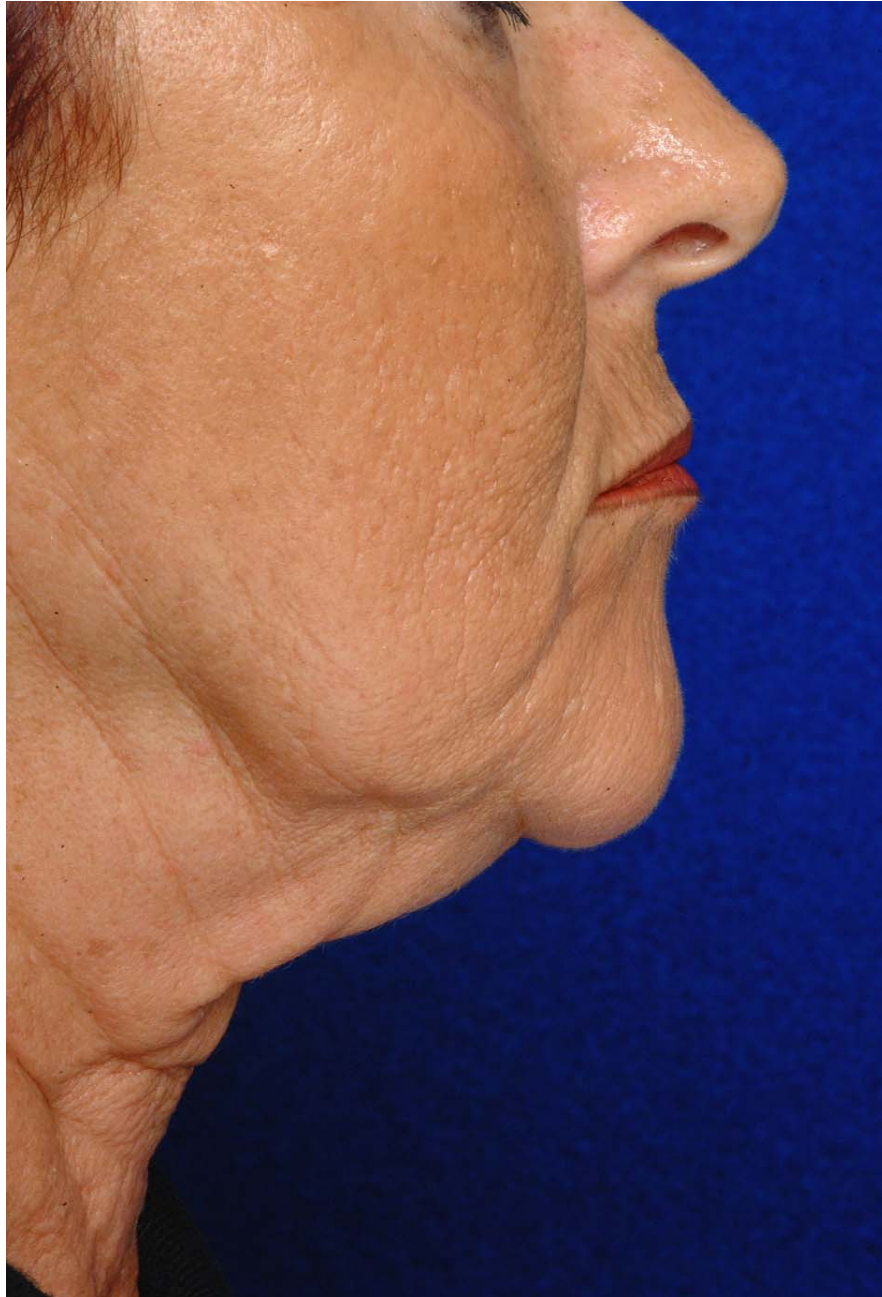

Clinical case n° 9
Fig. 9-08 chin-neck close-up



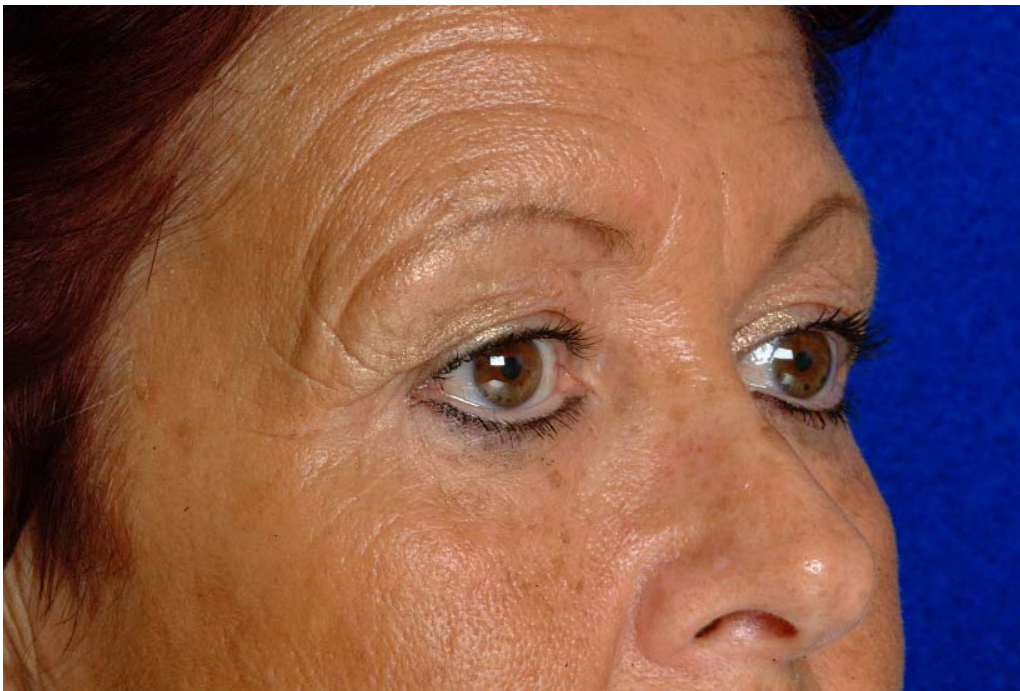

Clinical case n° 9
Fig. 9-09 eye oblique view



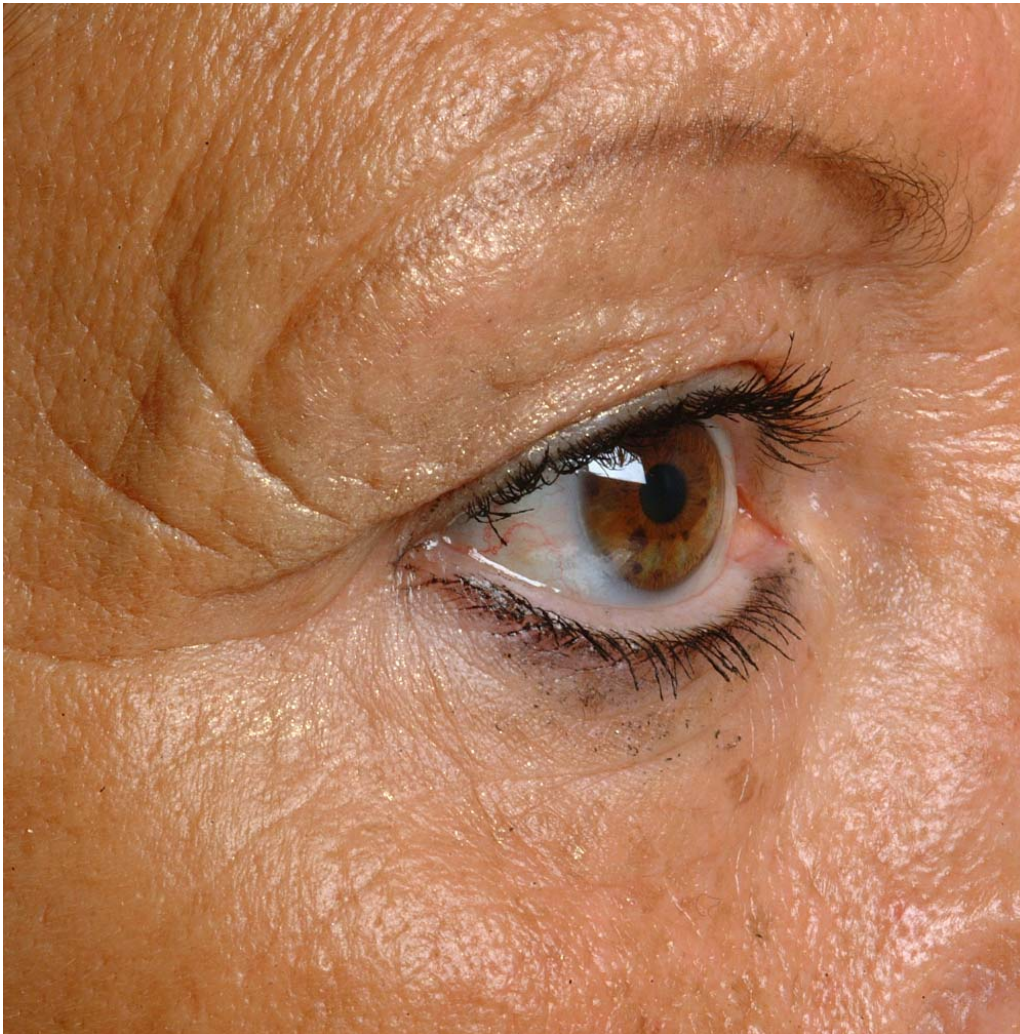

Clinical case n° 9
Fig. 9-10 eye close-up